AMSER Case of the Month: March 2020

Impaired Consciousness





Norhan Shamloul, MS4 Drexel University College of Medicine Windy Matich, MD Matthew Hartman, MD Allegheny Health Network



Patient Presentation

- 30 year old female with PMH complete heart block s/p pacemaker, tricuspid valve endocarditis, IV drug abuse, acute septic pulmonary embolism found unresponsive in her home by EMS
- Per EMS, it was unclear how long the patient had been unresponsive
- Drug paraphernalia was noted to be present near the patient
- Patient was in pulseless electrical activity (PEA) and CPR was initiated
- Patient received 9 mg Epinephrine, 1 mg Atropine, 1 mg Bicarb on the field
- Return of spontaneous respiration (ROSC) achieved
- No intact neurological reflexes



Pertinent Labs

• ABG:

Cardiac Enzymes:

Troponin T: 7.78 ng/ml

- pH, Blood Gas: 7.011
- PACO₂: 46.9 mmHg
- PO₂ Arterial: 209.0 mmHg
- %HBO₂: 95.8
- Carboxyhemoglobin: 0.6%



What Imaging Should We Order? ACR Appropriateness Criteria

American College of Radiology ACR Appropriateness Criteria® Acute Mental Status Change, Delirium, and New Onset Psychosis

<u>Variant 1:</u> Acute mental status change. Increased risk for intracranial bleeding (ie, anticoagulant use, coagulopathy), hypertensive emergency, or clinical suspicion for intracranial infection, mass, or elevated intracranial pressure. Initial imaging.

Procedure	Appropriateness Category	Relative Radiation Level	
CT head without IV contrast	Usually Appropriate	***	
MRI head without IV contrast	Usually Appropriate	0	
MRI head without and with IV contrast	May Be Appropriate	0	
CT head without and with IV contrast	May Be Appropriate	***	
CT head with IV contrast	Usually Not Appropriate	ତ ତ ତ	

This imaging modality was ordered by the ER physician

NEW AUTO



Findings (unlabeled)

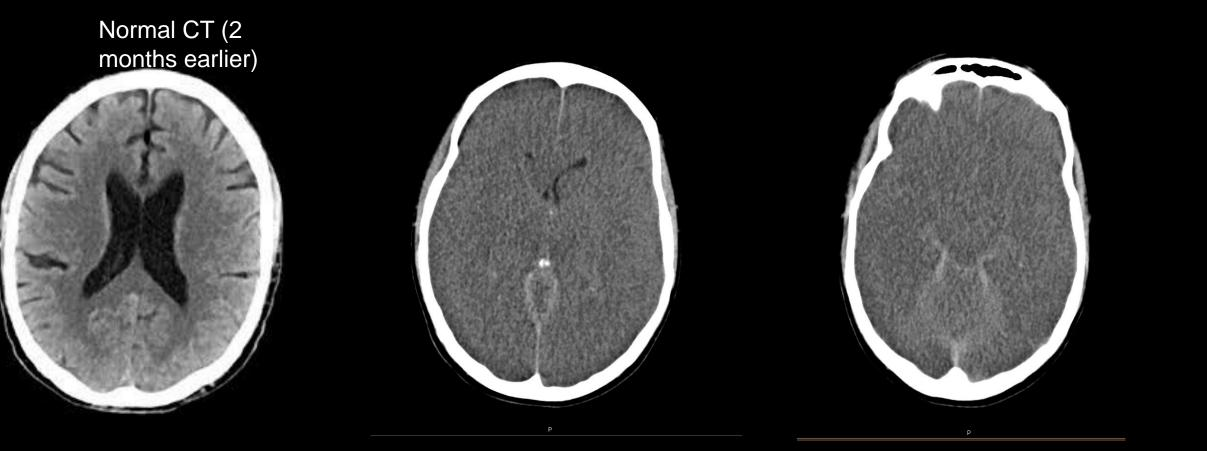



Findings: (labeled)

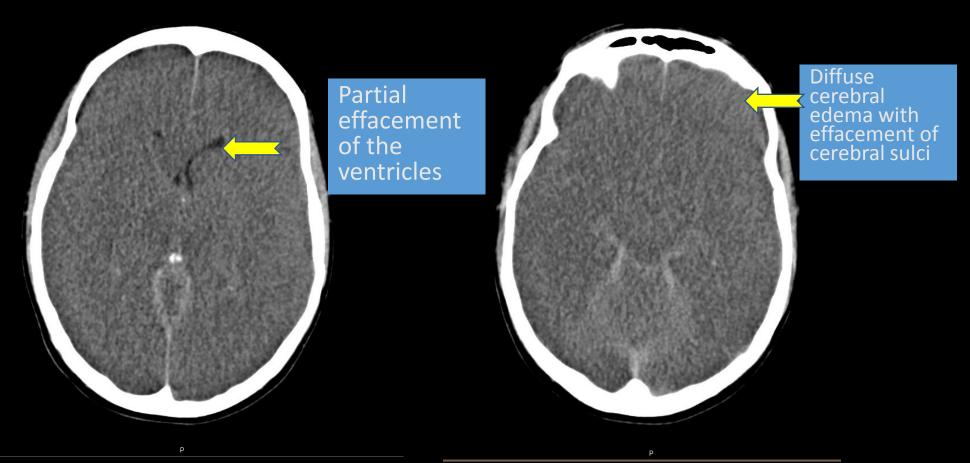

MSER

Findings from a compantion case (unlabeled)

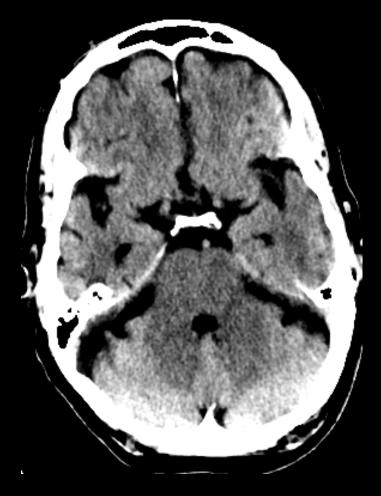

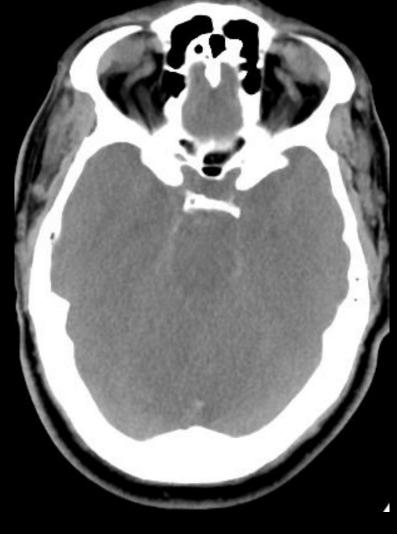

Normal- 2 months PTA

Current scan

At the level of the skull base.

Findings: Effacement of the supersellar cistern, sulcal effacement. Indicating herniation

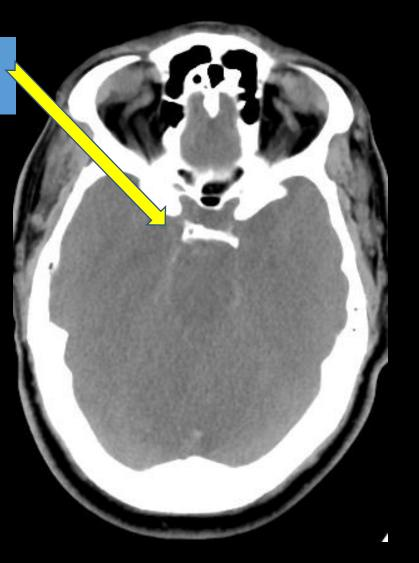

At the level of the skull base.

Final Dx:

Anoxic Brain Injury



Case Discussion (1-3 slides)

- Non-Contrast Head Computed Tomography (CT) demonstrated diffuse loss of gray-white differentiation compatible with severe cerebral edema
- Associated mass effect including effacement of cerebral sulci, partial but near complete effacement of the basal cisterns, partial effacement of the ventricles, uncal and transtentorial herniation



Anoxic – Ischemic Brain Injury

- Most often results from insults such as cardiac arrest (as in this case), head trauma, vascular catastrophe, poisoning (drug overdose)
- Many patients will expire without recovering awareness
- Cerebral edema and transtentorial herniation is a feared and deadly complication

References:

-Hypothermia after Cardiac Arrest Study Group. Mild therapeutic hypothermia to improve the neurologic outcome after cardiac arrest. N Engl J Med 2002; 346:549.

-Saposnik G, Maurino J, Saizar R, Bueri JA. Spontaneous and reflex movements in 107 patients with brain death. Am J Med 2005; 118:311.

- Estraneo A, Moretta P, Loreto V. Late recovery after traumatic, anoxic, or hemorrhagic long-lasting vegetative state. Neurology 2010; 75:239.

