# AMSER Case of the Month September 2021

#### 42-year-old female with palpable masses on left arm

Austin Ruediger, MS3 – Drexel University College of Medicine
Anand Rajan, MD – Diagnostic Radiology Resident PGY-3, Allegheny Health Network
William Peterson, MD – Musculoskeletal Division, Allegheny Health Network
Michael Howell, MD – Musculoskeletal Division, Allegheny Health Network







#### Patient Presentation

- HPI- 42 year old female presented with a one month history of painless lumps to the left elbow and associated paresthesia of the left 4<sup>th</sup> and 5<sup>th</sup> digit.
- No fever or history of trauma
- No significant past medical or surgical history
- PE- There are two distinct roughly 1 cm soft tissue masses at the medial aspect of the left elbow.



# What Imaging Should We Order?



## Select the applicable ACR Appropriateness Criteria

#### Variant 1: Soft-tissue mass. Superficial or palpable. Initial imaging study.

Procedure	Appropriateness Category	Relative Radiation Level
X-ray area of interest	Usually Appropriate	Varies
US area of interest	Usually Appropriate	0
MRI area of interest without IV contrast	May Be Appropriate (Disagreement)	0
CT area of interest with IV contrast	Usually Not Appropriate	Varies
CT area of interest without and with IV contrast	Usually Not Appropriate	Varies
CT area of interest without IV contrast	Usually Not Appropriate	Varies
FDG-PET/CT area of interest	Usually Not Appropriate	<del>ଡଡ଼ଡ</del> ଡ
MRI area of interest without and with IV contrast	Usually Not Appropriate	0

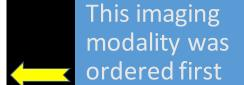



# Ultrasound

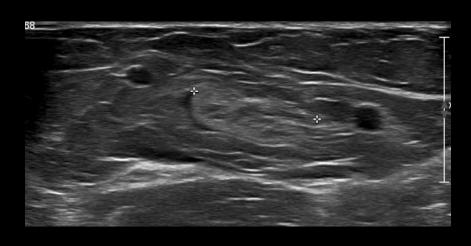

US superior mass left medial elbow

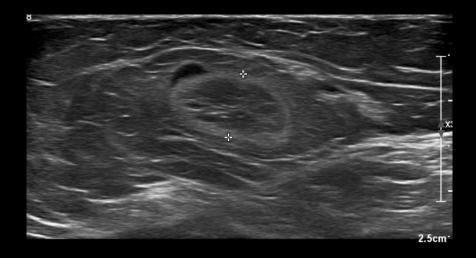

US inferior mass left medial elbow



# Ultrasound (labeled)

#### Subcutaneous fat

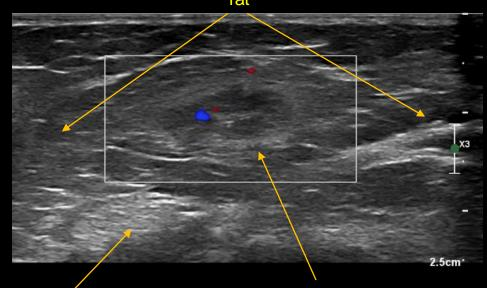

Muscle

Superior echogenic focus at the medial aspect of the left elbow measuring 1.4 x 0.6 x 1.4 cm That is homogeneously hyperechoic but does have some internal areas of decreased echogenicity.

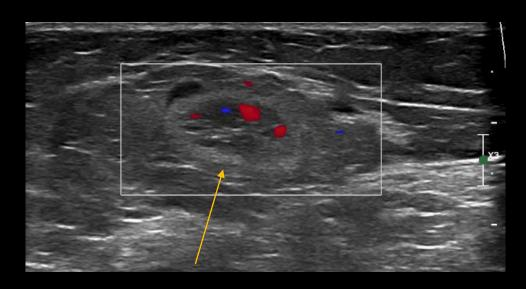

Inferior echogenic focus at the medial aspect of the elbow measuring 1.7 x 0.7 x 1.4 cm with central hypoechogenicity with internal color Doppler flow.

# Ultrasound findings are inconclusive and atypical for lipoma

What Imaging Should We Order Next?



#### Select the applicable ACR Appropriateness Criteria

<u>Variant 3:</u> Soft-tissue mass. Nondiagnostic initial evaluation (ultrasound and/or radiograph). Next imaging study.

Procedure	Appropriateness Category	Relative Radiation Level
MRI area of interest without and with IV contrast	Usually Appropriate	0
MRI area of interest without IV contrast	Usually Appropriate	0
CT area of interest with IV contrast	May Be Appropriate (Disagreement)	Varies
CT area of interest without IV contrast	May Be Appropriate	Varies
CT area of interest without and with IV contrast	Usually Not Appropriate	Varies
FDG-PET/CT area of interest	Usually Not Appropriate	***

This imaging modality was ordered next



## MRI Humerus

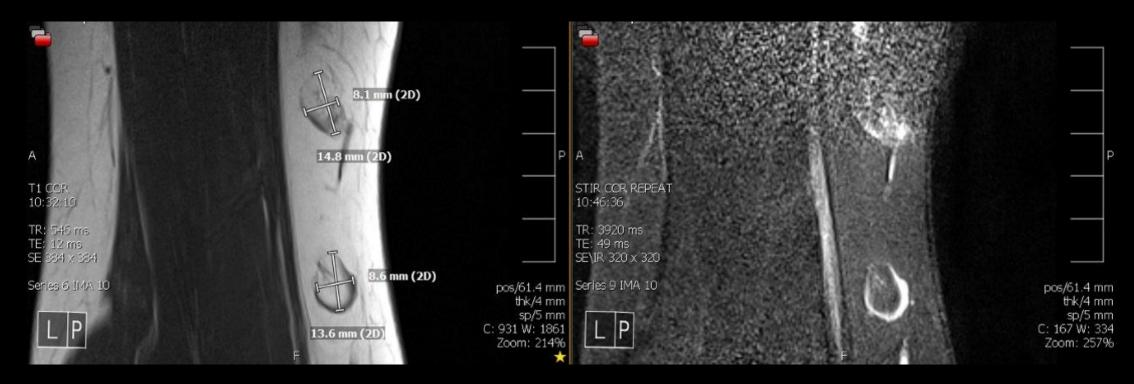

T1 Coronal STIR Coronal



## MRI Humerus (labeled)

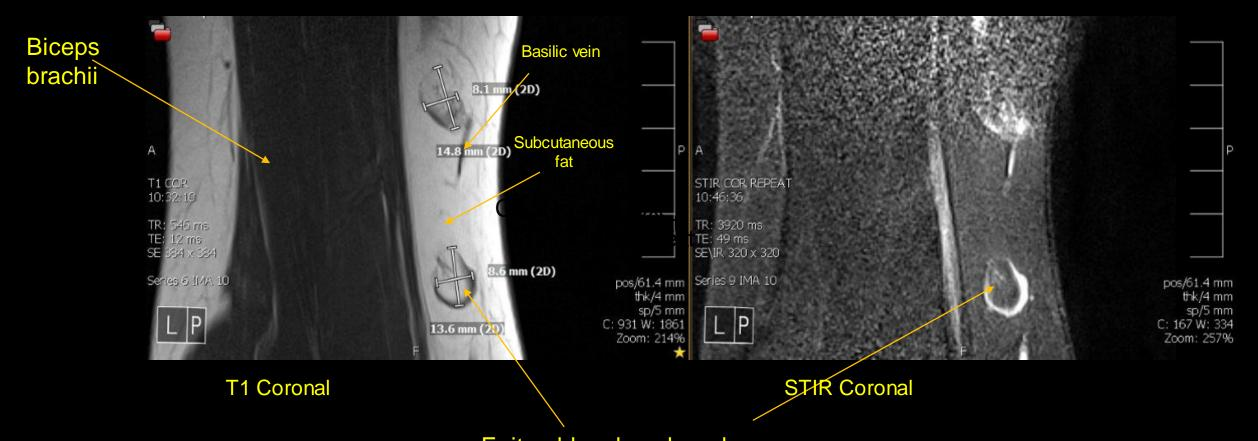

Epitrochlear lymph nodes normal in appearance with thin cortex, reniform morphology and preserved fatty hila



## MRI

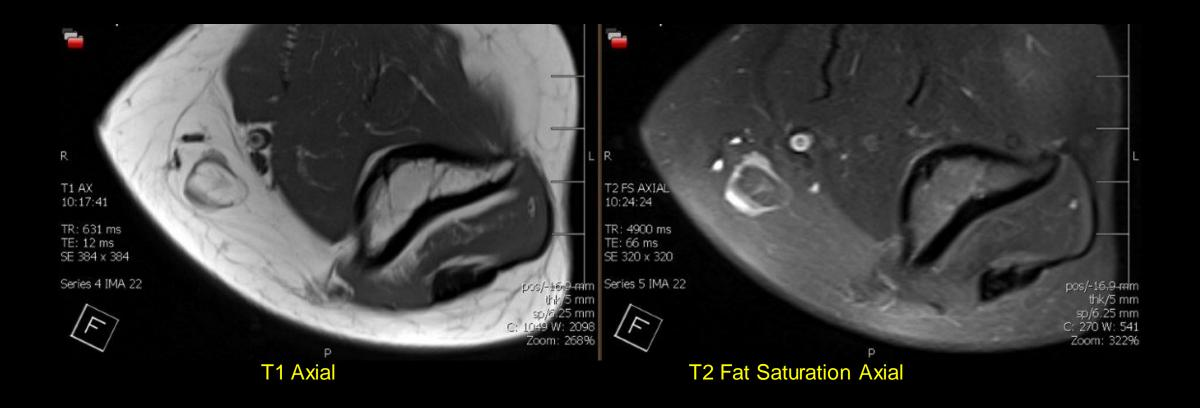



#### MRI

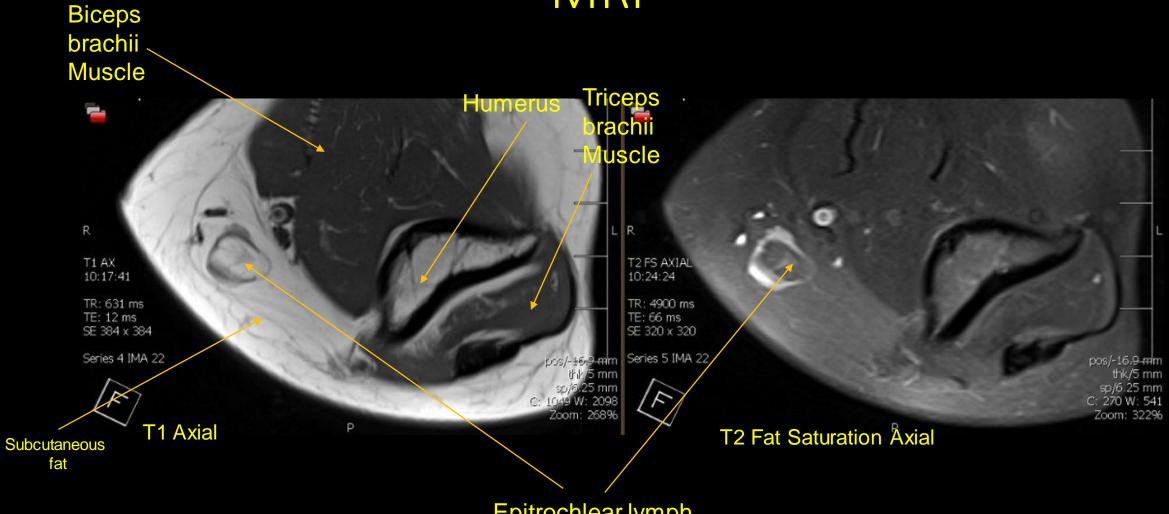

Epitrochlear lymph node



#### Final Dx:

Epitrochlear lymph nodes of normal morphology



#### Epitrochlear lymph node

- This case illustrates how normal anatomy can sometimes raise suspicion for pathology.
- Clinicians are occasionally unfamiliar with the distribution of epitrochlear lymph nodes.
- Normal epitrochlear lymph nodes
  - Typically located in the subcutaneous tissue on medial elbow a few cm above the humeral epitrochlea (medial epicondyle).
  - There are most commonly 2 epitrochlear nodes but anywhere from 1-4 may be present
  - Typically drain lymph from 4th and 5th digits and medial aspect of hand



#### DDx palpable mass medial elbow

- Consider nodal and extranodal causes
- Nodal causes
  - Lymphadenitis (skin infection, tuberculous, sarcoid)
  - Lymphoma
  - Metastatic lymphadenopathy (melanoma most common)
- Extranodal causes
  - Tumors (median nerve tumors, fibromas, hemangiomas, lipomas)
  - Sebaceous cyst
  - Abscess



#### Lymph node imaging characteristics

- Important distinguishing features:
  - Size (longitudinal and transverse diameters)
  - Shape
  - Borders (Sharp or ill defined)
  - Appearance of hilum
  - Thickness and structure of cortex)
- On US lymph nodes have large central hyperechogenicity and a thin hypoechoic cortex with hilar type vascularization
- MRI can provide additional information on node morphology, intensity changes, and contrast enhancement.



#### References:

- Catalano O, Nunziata A, Saturnino PP, Siani A. Epitrochlear lymph nodes: Anatomy, clinical aspects, and sonography features. Pictorial essay(). J Ultrasound. 2010;13(4):168-174. doi:10.1016/j.jus.2010.10.010
- Kransdorf MJ, Murphey MD, Wessell DE, Cassidy RC, Czuczman GJ, Demertzis JL, Lenchik L, Motamedi K, Pierce JL, Sharma A, Walker EA, Ying-Kou Yung E, Beaman FD. ACR Appropriateness Criteria® Soft-Tissue Masses. J Am Coll Radiol. 2018 May;15(5S):S189-S197. doi: 10.1016/j.jacr.2018.03.012.
- Shirakawa T., Miyamoto Y., Yamagishi J., Fukuda K., Tada S. Color/power Doppler sonographic differential diagnosis of superficial lymphadenopathy: metastasis, malignant lymphoma, and benign process. *J Ultrasound Med.* 2001;20:525–532.
- Torabi M., Aquino SL., Harisinghani, MG. Current Concepts in Lymph Node Imaging . J Nucl Med. 2004; 45:1509–1518

